MANIPAL UNIVERSITY

THIRD BDS DEGREE EXAMINATION – DECEMBER 2013

SUBJECT: GENERAL MEDICINE (ESSAY)
(NEW REGULATION)

Friday, December 06, 2013

Time: 14:15 – 17:00 Hrs.   Maximum Marks: 60

✍ **Answer ALL questions.**

1. Discuss the etiology, clinical features, management and complications of cirrhosis of liver.

$$(2+3+3+2 = 10 \text{ marks})$$

2. Discuss etiology, clinical features, complication and management of infective endocarditis.

$$(1+2+3+4 = 10 \text{ marks})$$

3. **Write short notes on:**

3A. Clinical features and treatment of bronchial asthma

3B. Amoebic dysentery

3C. Etiology and treatment of acute renal failure

3D. Pneumothorax

3E. Oral manifestations of hematological diseases

3F. Clinical features, diagnosis and treatment of acute bacterial meningitis

3G. Protein energy malnutrition (PEM)

3H. Clinical features and treatment of thyrotoxicosis

3I. Hypocalcemia

3J. Complications and treatment of Falciparum malaria

$$(4\times10 = 40 \text{ marks})$$

〰〰〰〰

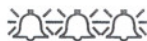

MANIPAL UNIVERSITY

THIRD BDS DEGREE EXAMINATION – DECEMBER 2013

SUBJECT: GENERAL MEDICINE (ESSAY)
(OLD REGULATION)

Friday, December 06, 2013

Time: 14.30 – 17.00 Hours

Maximum Marks: 80

1. Discuss etiology, clinical features and management of lung abscess.

(2+4+4 = 10 marks)

2. **Short notes:**

2A. Graves' disease

2B. Atrial fibrillation

2C. Jones' criteria

2D. Syncope

2E. Name the organisms causing malaria and outline the management of complicated falciparum malaria

2F. Nephritic syndrome

2G. Helicobacter pylori

2H. Amoebiasis

2I. Cardiac arrest

2J. Migraine

(5×10 = 50 marks)

3. **Short answer questions:**

3A. Name two cyanotic heart diseases

3B. Name two second line anti tubercular drugs

3C. Two causes for pan systolic murmur

3D. Two causes of massive splenomegaly

3E. Name two hemolytic anemias

3F. Name two newer anti epileptic agents

3G. Name two causes of exudative pleural effusion

3H. Two complications of diabetes mellitus

3I. Two complications of cirrhosis of liver

3J. Two types of bronchogenic carcinoma

(2×10 = 20 marks)

〄〄〄〄〄